

Patient Name	Mrs. SUSHMA	Client Name	Walk-in	Specimen Received	19/12/19
Age/Sex	45YRS/F			Specimen Type	Tissue
Patient ID	011912190244			Collection Date	19/12/19
Specimen ID	MOLQ/B-2403/19			Report Date	24/12/19

SURGICAL PATHOLOGY REPORT

Uterus with Cervix

DIAGNOSIS

LEIOMYOMA

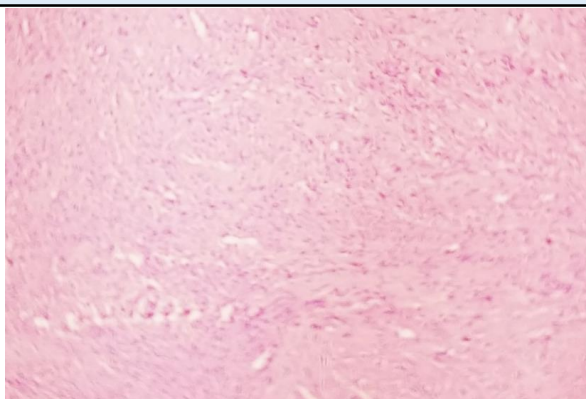

SPECIMEN

Uterus with Cervix

GROSS

Received 9.5x6 cm uterus with cervix with unilateral adnexa. Ovary size 3x2 cm .

Microscopy

Section examined shows

- 1)Endometrium with proliferative phase
- 2)Myometrium with Superficial adenomyosis
- 3)Cervix with mononuclear inflammatory cells
- 4)Ovary and tube unremarkable
- 5)Fibroid with interlacing muscle bundle

Note : All biopsy specimen will be stored for 15 (fifteen)days, block and slides for 5(five) years only from the time of receipt at the laboratory. No request ,for any of the above ,will be entertained after the due date.

Reference

- i) Rosai and Ackerman's Surgical Pathology.
- ii) Modern Surgical Pathology.

Gulshan Yadav, MD
Consultant Pathologist