

**Patient Name** Mr. MITHUN  
**Age/Sex** 40YRS/M  
**Patient ID** 011912190187  
**Specimen ID** MOLQ/B-2400/19

**Client Name** Ektaa Hospital

**Specimen Received** 19/12/19  
**Specimen Type** Tissue  
**Collection Date** 19/12/19  
**Report Date** 24/12/19

## SURGICAL PATHOLOGY REPORT

### Swelling right wrist

#### DIAGNOSIS

**GANGLION**

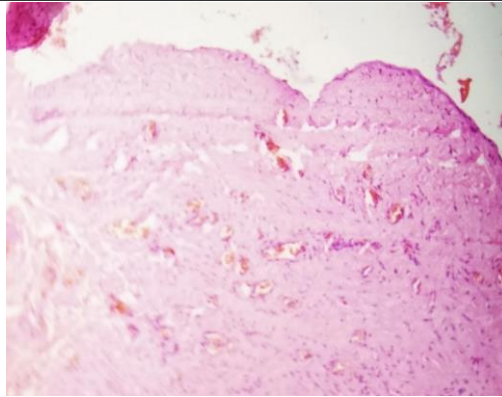

#### SPECIMEN

Swelling right wrist

#### GROSS

Received 1x1cm grayish white tissue piece.

#### Microscopy

Section examined shows fibrocollagenous tissue ,mature adipose cells and blood vessels ,nerve bundle.

No granuloma seen. No malignant cells seen.

**Note** : All biopsy specimen will be stored for 15 (fifteen)days, block and slides for 5(five) years only from the time of receipt at the laboratory. No request ,for any of the above ,will be entertained after the due date.

#### Reference

- i) Rosai and Ackerman's Surgical Pathology.
- ii) Modern Surgical Pathology.

  
**Gulshan Yadav, MD**  
Consultant Pathologist