

Patient Name Ms. MAYAGOZEL
Age/Sex 46YRS/F
Patient ID 011912190186
Specimen ID MOLQ/B-2399/19

Client Name Polaris Hospital

Specimen Received 19/12/19
Specimen Type Tissue
Collection Date 19/12/19
Report Date 24/12/19

SURGICAL PATHOLOGY REPORT

Uterus with Cervix

DIAGNOSIS

LEIOMYOMA

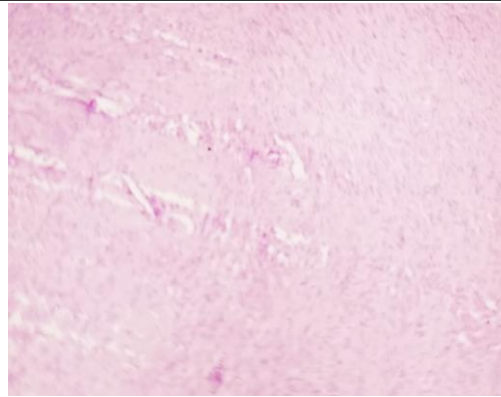

SPECIMEN

Uterus with Cervix

GROSS

Received 12x7 cm uterus with cervix with bilateral adnexa. Ovary size 1x2 cm, 3x2 cm(cut section shows multiloculated cyst). Cut section shows multiple fibroid largest measuring 3.9x4 cm.

Microscopy

Section examined shows

- 1)Endometrium with proliferative phase
- 2)Myometrium with adenomyosis
- 3)Cervix with mononuclear inflammatory cells
- 4)Ovary with simple cyst and tube unremarkable
- 5)Other ovary simple cyst and tube unremarkable
- 6)Fibroid with interlacing muscle bundle

Note : All biopsy specimen will be stored for 15 (fifteen)days, block and slides for 5(five) years only from the time of receipt at the laboratory. No request ,for any of the above ,will be entertained after the due date.

Reference

- i) Rosai and Ackerman's Surgical Pathology.
- ii) Modern Surgical Pathology.


Gulshan Yadav, MD
Consultant Pathologist