

<b>Patient Name</b>	Mrs. KIRAN	<b>Client Name</b>	Chiranjeev Path Lab	<b>Specimen Received</b>	19/12/19
<b>Age/Sex</b>	38YRS/F			<b>Specimen Type</b>	Tissue
<b>Patient ID</b>	011912190122			<b>Collection Date</b>	19/12/19
<b>Specimen ID</b>	MOLQ/B-2397/19			<b>Report Date</b>	24/12/19

## SURGICAL PATHOLOGY REPORT

### Uterus with Cervix

#### DIAGNOSIS

**LEIOMYOMA**

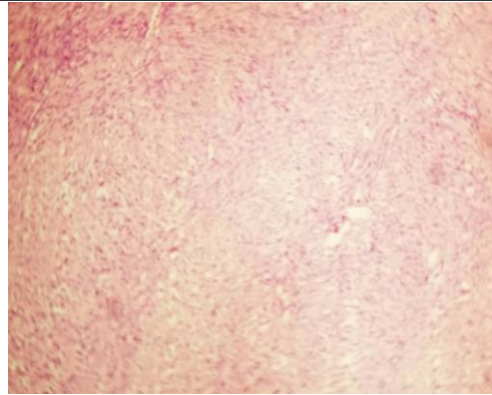

#### SPECIMEN

Uterus with Cervix

#### GROSS

Received 8x6 cm uterus with cervix. Cut section shows 1x1cm fibroid (obliterating endometrial cavity).

#### Microscopy

Section examined shows

- 1) Myometrium with muscle bundles
- 2) Cervix with mononuclear inflammatory cells
- 3) Fibroid with interlacing muscle bundle

**Note :** All biopsy specimen will be stored for 15 (fifteen) days, block and slides for 5 (five) years only from the time of receipt at the laboratory. No request ,for any of the above ,will be entertained after the due date.

#### Reference

- i) Rosai and Ackerman's Surgical Pathology.
- ii) Modern Surgical Pathology.

  
**Gulshan Yadav, MD**  
**Consultant Pathologist**