

Patient Name Mrs. KAMLESH
Age/Sex 43YRS/F
Patient ID 011912180170
Specimen ID MOLQ/B-2386/19

Client Name Civil Hospital Sec-10e

Specimen Received 18/12/19
Specimen Type Tissue
Collection Date 18/12/19
Report Date 21/12/19

SURGICAL PATHOLOGY REPORT

Uterus with Cervix

DIAGNOSIS

CHRONIC CERVICITIS

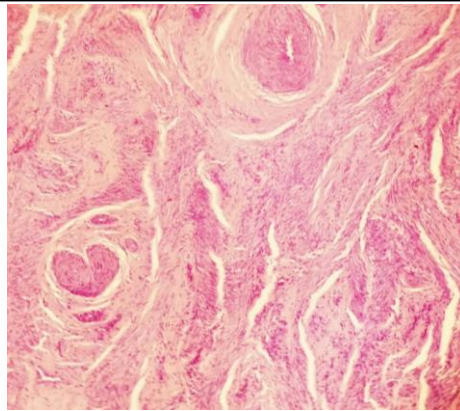

SPECIMEN

Uterus with Cervix

GROSS

Received 8x4.5 cm uterus with Prolapsed cervix .

Microscopy

Section examined shows

- 1)Endometrium with proliferative phase
- 2)Myometrium with adenomyosis
- 3)Cervix with mononuclear inflammatory cells

Note : All biopsy specimen will be stored for 15 (fifteen)days, block and slides for 5(five) years only from the time of receipt at the laboratory. No request ,for any of the above ,will be entertained after the due date.

Reference

- i) Rosai and Ackerman's Surgical Pathology.
- ii) Modern Surgical Pathology.


Gulshan Yadav, MD
Consultant Pathologist