

**Patient Name** Ms. GYANTI MISHRA **Client Name** Umkal Hospital  
**Age/Sex** 69YRS/F  
**Patient ID** 011912180154  
**Specimen ID** MOLQ/B-2385/19

**Specimen Received** 18/12/19  
**Specimen Type** Tissue  
**Collection Date** 18/12/19  
**Report Date** 21/12/19

## SURGICAL PATHOLOGY REPORT

### Gall Bladder

#### DIAGNOSIS

CHOLECYSTITIS .

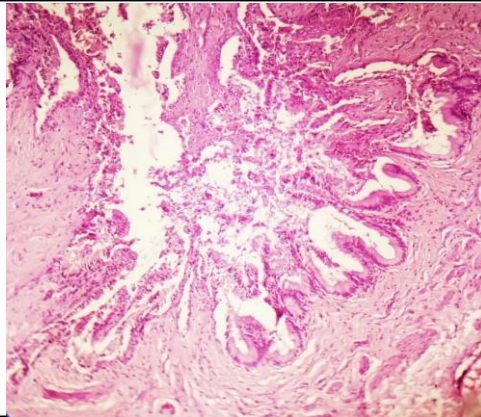

#### SPECIMEN

Gall Bladder

#### GROSS

Received 3.9x2.8cm long gall bladder.  
already Cut Open no stones. wall thickness 0.3mm

#### Microscopy

Section examined shows ulcerative mucosa and Rokitansky-Aschoff sinuses (irregularly shaped tubular structures lined by cuboidal lining epithelium with round to oval nucleus) with fibro collagenous tissue and inflammatory cells (lymphocytes).

**Note :** All biopsy specimen will be stored for 15 (fifteen) days, block and slides for 5 (five) years only from the time of receipt at the laboratory. No request, for any of the above, will be entertained after the due date.

#### Reference

- i) Rosai and Ackerman's Surgical Pathology.
- ii) Modern Surgical Pathology.

  
**Gulshan Yadav, MD**  
Consultant Pathologist