

Patient Name Mrs. AMARAWATI
Age/Sex 35YRS/F
Patient ID 011912160278
Specimen ID MOLQ/B-2369/19

Client Name Goyal Nursing Home, Palwal

Specimen Received 16/12/19
Specimen Type Tissue
Collection Date 16/12/19
Report Date 20/12/19

SURGICAL PATHOLOGY REPORT

Swelling Left thigh

DIAGNOSIS

LIPOMA

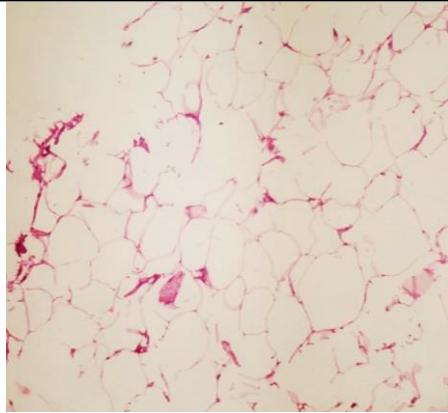

SPECIMEN

Swelling Left thigh

GROSS

Received 2.9x1.2cm yellowish tissue piece.


Microscopy

Section examined shows mature adipose cells with few inflammatory cells
No granuloma seen. No malignant cells seen.

Note : All biopsy specimen will be stored for 15 (fifteen)days, block and slides for 5(five) years only from the time of receipt at the laboratory. No request ,for any of the above ,will be entertained after the due date.

Reference

- i) Rosai and Ackerman's Surgical Pathology.
- ii) Modern Surgical Pathology.



Gulshan Yadav, MD
Consultant Pathologist