

Patient Name	Mrs. SEEMA BANSAL	Client Name	Pushpanjali Hospital (Rewari)	Specimen Received	16/12/19
Age/Sex	45YRS/F			Specimen Type	Tissue
Patient ID	011912160231			Collection Date	16/12/19
Specimen ID	MOLQ/B-2367/19			Report Date	20/12/19

SURGICAL PATHOLOGY REPORT

Uterus with Cervix

DIAGNOSIS

CHRONIC CERVICITIS

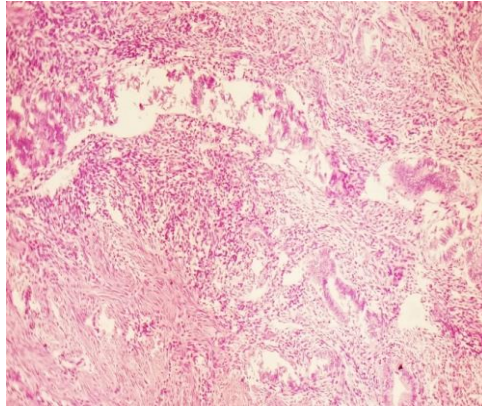

SPECIMEN

Uterus with Cervix

GROSS

Received 10.5x12 cm uterus with cervix already cut
Open with bilateral tubes.

Microscopy

Section examined shows

- 1) Endometrium with proliferative phase
- 2) Myometrium with adenomyosis
- 3) Cervix with mononuclear inflammatory cells
- 4) Bilateral tubes are unremarkable

Note : All biopsy specimen will be stored for 15 (fifteen) days, block and slides for 5 (five) years only from the time of receipt at the laboratory. No request, for any of the above, will be entertained after the due date.

Reference

- i) Rosai and Ackerman's Surgical Pathology.
- ii) Modern Surgical Pathology.


Gulshan Yadav, MD
Consultant Pathologist