

**Patient Name** Mrs. MANOWARA BIBI  
**Age/Sex** 35YRS/F  
**Patient ID** 011912140066  
**Specimen ID** MOLQ/B-2348/19

**Client Name** Kriti Hospital

**Specimen Received** 14/12/19  
**Specimen Type** Tissue  
**Collection Date** 14/12/19  
**Report Date** 18/12/19

## SURGICAL PATHOLOGY REPORT

### Uterus with Cervix

#### DIAGNOSIS

CHRONIC CERVICITIS

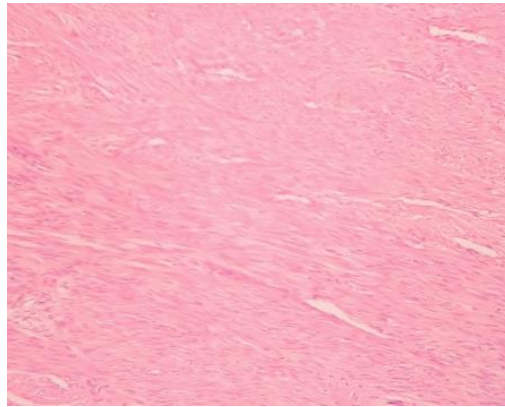

#### SPECIMEN

Uterus with Cervix

#### GROSS

Received 7x4 cm uterus with cervix.

#### Microscopy

Section examined shows

- 1) Endometrium with proliferative phase
- 2) Myometrium with muscle bundles
- 3) Cervix with mononuclear inflammatory cells

**Note :** All biopsy specimen will be stored for 15 (fifteen) days, block and slides for 5 (five) years only from the time of receipt at the laboratory. No request, for any of the above, will be entertained after the due date.

#### Reference

- i) Rosai and Ackerman's Surgical Pathology.
- ii) Modern Surgical Pathology.

  
**Gulshan Yadav, MD**  
Consultant Pathologist