

Patient Name Mrs. MUNITA
Age/Sex 35YRS/F
Patient ID 011912130033
Specimen ID MOLQ/B-2346/19

Client Name Kriti Hospital

Specimen Received 13/12/19
Specimen Type Tissue
Collection Date 13/12/19
Report Date 17/12/19

SURGICAL PATHOLOGY REPORT

Left Fallopian Tube

DIAGNOSIS

TUBE IS CONFIRMED AND UNREMARKABLE.

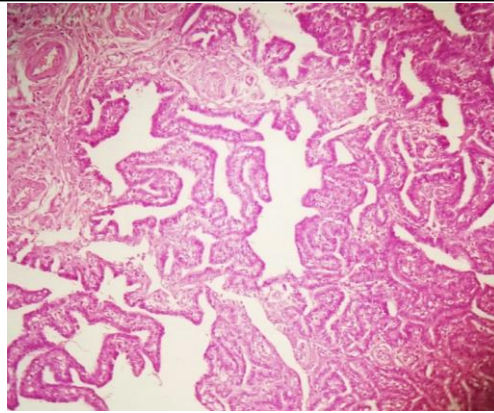

SPECIMEN

Left Fallopian Tube

GROSS

Received 0.5x1 cm tubular grayish white tissue piece.

Microscopy

Tube is confirmed and unremarkable.

Note : All biopsy specimen will be stored for 15 (fifteen)days, block and slides for 5(five) years only from the time of receipt at the laboratory. No request ,for any of the above ,will be entertained after the due date.

Reference

- Rosai and Ackerman's Surgical Pathology.
- Modern Surgical Pathology.


Gulshan Yadav, MD
Consultant Pathologist