

Patient Name Miss. NISHA
Age/Sex 12YRS/F
Patient ID 011912120260
Specimen ID MOLQ/B-2342/19

Client Name Pushpanjali Hospital (Rewari)

Specimen Received 12/12/19
Specimen Type Tissue
Collection Date 12/12/19
Report Date 17/12/19

SURGICAL PATHOLOGY REPORT
? Ganglion Right Wrist.

DIAGNOSIS

GANGLION CYST.
CONSENSUS WITH CLINICAL FINDINGS.

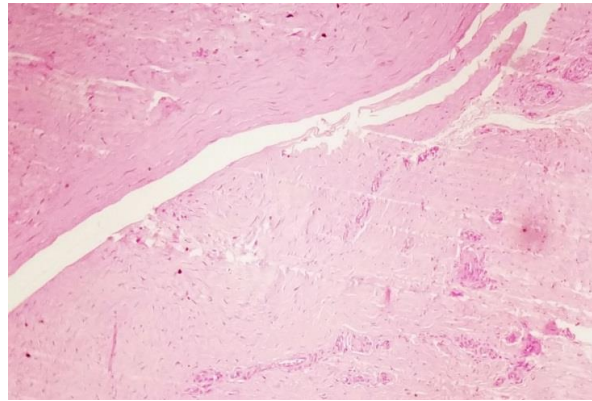

SPECIMEN

? Ganglion Right Wrist.

GROSS

Received 1x1 cm grayish white tissue piece.

Microscopy

Section examined shows nerve bundles, fibrocollagenous tissue.

No granuloma seen. No malignant cells seen.

Note : All biopsy specimen will be stored for 15 (fifteen)days, block and slides for 5(five) years only from the time of receipt at the laboratory. No request ,for any of the above ,will be entertained after the due date.

Reference

- i) Rosai and Ackerman's Surgical Pathology.
- ii) Modern Surgical Pathology.


Gulshan Yadav, MD
Consultant Pathologist