

**Patient Name** Mrs. RATI  
**Age/Sex** 44YRS/F  
**Patient ID** 011912120202  
**Specimen ID** MOLQ/B-2336/19

**Client Name** Goyal Nursing Home, Palwal  
**Specimen Received** 12/12/19  
**Specimen Type** Tissue  
**Collection Date** 12/12/19  
**Report Date** 16/12/19

## SURGICAL PATHOLOGY REPORT

### Swelling right sholder

#### DIAGNOSIS

LIPOMA

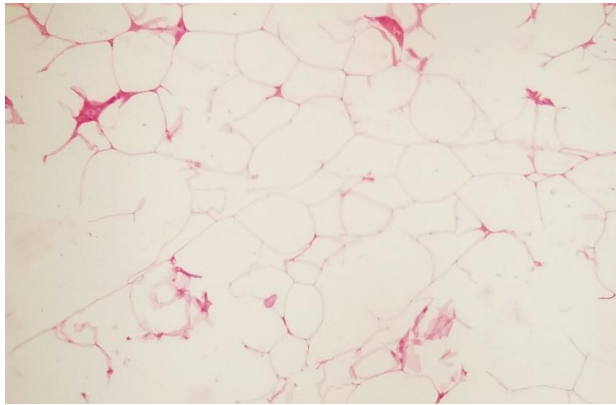

#### SPECIMEN

Swelling right sholder

#### GROSS

Received Two Yellowish tissue piece measuring 1.3x1cm and 1x1cm.

#### Microscopy

Section examined shows mature adipose cells and few inflammatory cells.  
No granuloma seen. No malignant cells seen.

**Note :** All biopsy specimen will be stored for 15 (fifteen)days, block and slides for 5(five) years only from the time of receipt at the laboratory. No request ,for any of the above ,will be entertained after the due date.

#### Reference

- i) Rosai and Ackerman's Surgical Pathology.
- ii) Modern Surgical Pathology.

  
**Gulshan Yadav, MD**  
Consultant Pathologist