

Patient Name	Mrs. KESAR	Client Name	SBS Diagnostic Centre	Specimen Received	07/12/19
Age/Sex	70YRS/F			Specimen Type	Tissue
Patient ID	011912070262			Collection Date	07/12/19
Specimen ID	MOLQ/B-2309/19			Report Date	13/12/19

SURGICAL PATHOLOGY REPORT
Lump from right middle finger

DIAGNOSIS

**BENIGN MESENCHYMAL LESION
(SUGGESTIVE OF FIBROLIPOMA)**

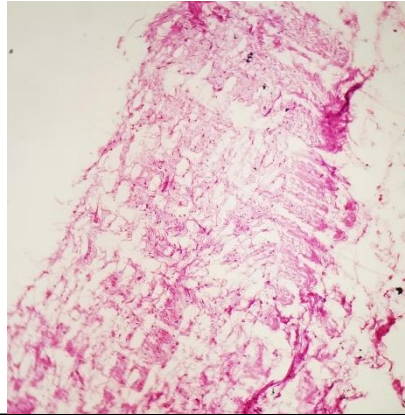

SPECIMEN

Lump from right middle finger

GROSS

Received 3.1x2.8 cm yellowish tissue piece.

Microscopy

1. Section examined shows fibrocollagenous tissue, blood vessels, nerve bundle and few areas of mature adipose cells .
2. No granuloma seen.
3. No malignant cells seen.

Note : All biopsy specimen will be stored for 15 (fifteen)days, block and slides for 5(five) years only from the time of receipt at the laboratory. No request ,for any of the above ,will be entertained after the due date.

Reference

- i) Rosai and Ackerman's Surgical Pathology.
- ii) Modern Surgical Pathology.


Gulshan Yadav, MD
Consultant Pathologist