

Patient Name	Mrs. USHA	Client Name	Gobind Hospital	Specimen Received	07/12/19
Age/Sex	35YRS/F			Specimen Type	Tissue
Patient ID	011912070151			Collection Date	07/12/19
Specimen ID	MOLQ/B-2304/19			Report Date	12/12/19

SURGICAL PATHOLOGY REPORT
Sebaceous Cyst (Site not mentioned)

DIAGNOSIS

BENIGN MESENCHYMAL LESION

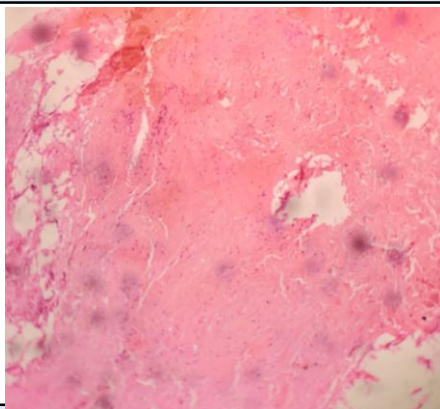

SPECIMEN

Sebaceous Cyst (Site not mentioned)

GROSS

Received multiple grayish white tissue piece.

Microscopy

1. Section examined shows keratin flakes, fibrocollagenous tissue, blood vessels, mature adipose cells.
2. No granuloma seen. No malignant cells seen.

Note : All biopsy specimen will be stored for 15 (fifteen)days, block and slides for 5(five) years only from the time of receipt at the laboratory. No request ,for any of the above ,will be entertained after the due date.

Reference

- i) Rosai and Ackerman's Surgical Pathology.
- ii) Modern Surgical Pathology.


Gulshan Yadav, MD
Consultant Pathologist