

<b>Patient Name</b>	<b>Ms. VIDHYA DEVI</b>	<b>Client Name</b>	Star Path Lab, NNL	<b>Specimen Received</b>	05-Dec-2019
<b>Age/Sex</b>	45 Years/Female			<b>Specimen Type</b>	Tissue
<b>Patient ID</b>	011912050192			<b>Collection Date</b>	05-Dec-2019
<b>Specimen ID</b>	MOLQ/B-2292/19			<b>Report Date</b>	09-Dec-2019

## SURGICAL PATHOLOGY REPORT

Foot solid mass (Side not mentioned)

### DIAGNOSIS

### HYPERKERATOTIC LESION

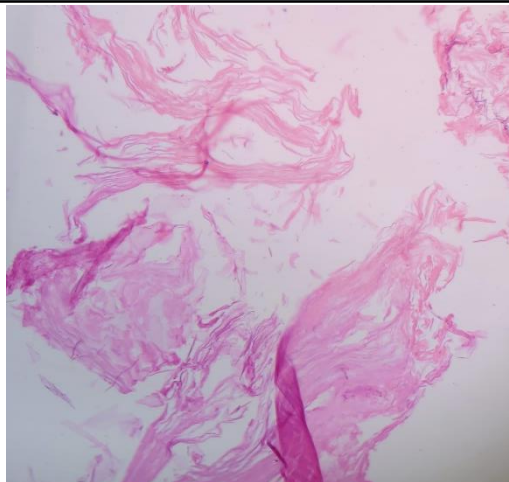

#### SPECIMEN

Foot solid mass (Side not mentioned)

#### GROSS

Received multiple grayish white tissue piece, 2x1 cm in aggregate.

#### Microscopy

1. Section examined shows keratin flakes.
2. No granuloma seen. No malignant cells seen.

**Note :** All biopsy specimen will be stored for 15 (fifteen)days, block and slides for 5(five) years only from the time of receipt at the laboratory. No request ,for any of the above ,will be entertained after the due date.

#### Reference

- i) Rosai and Ackerman's Surgical Pathology.
- ii) Modern Surgical Pathology.

A handwritten signature in black ink, appearing to read 'Gulshan', written over a light blue rectangular background.

**Gulshan Yadav, MD**  
Consultant Pathologist