

<b>Patient Name</b>	<b>Mr. ABDUL REHMAN</b>	<b>Client Name</b>	Ashtha Path Lab-B	<b>Specimen Received</b>	28-Nov-2019
<b>Age/Sex</b>	72 Years/Male			<b>Specimen Type</b>	Tissue
<b>Patient ID</b>	011911280189			<b>Collection Date</b>	28-Nov-2019
<b>Specimen ID</b>	MOLQ/B-2247/19			<b>Report Date</b>	07-Dec-2019

## SURGICAL PATHOLOGY REPORT

Left 4th and 5th toe

### DIAGNOSIS

**DYSPLASTIC SKIN LESION**  
**(WELL DIFFERENTIAIED SQUAMOUS CELL CARCINOMA)**  
**ADVICED- IHC (CYTOKERATINS)**



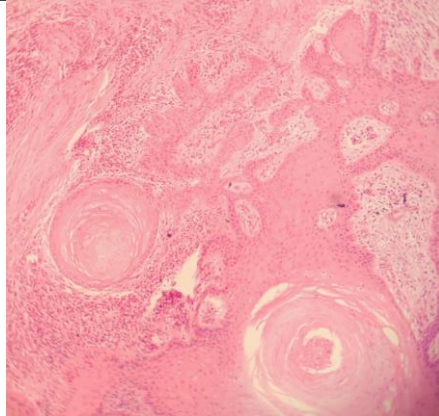

#### SPECIMEN

Left 4th and 5th toe

#### GROSS

Received 4x5cm grayish white tissue piece.

#### Microscopy

1. Section examined shows squamous lining epithelial with bony trabeculae and cartilage marrow fat.
2. Skin shows squamous lining epithelium with round nucleus with mild anisonucleosis with hyperkeratosis and parakeratosis .
3. Sections also shows keratin pearls with large number of inflammatory cells ( Polymorphs, Lymphocytes).

**Note :** All biopsy specimen will be stored for 15 (fifteen)days, block and slides for 5(five) years only from the time of receipt at the laboratory. No request ,for any of the above ,will be entertained after the due date.

#### Reference

- i) Rosai and Ackerman's Surgical Pathology.
- ii) Modern Surgical Pathology.

**Gulshan Yadav, MD**  
**Consultant Pathologist**