

Patient Name Mrs. SATYA WATI
Age/Sex 40YRS/F
Patient ID 011912030189
Specimen ID MOLQ/B-2279/19

Client Name Arban Hospital

Specimen Received 03/12/19
Specimen Type Tissue
Collection Date 03/12/19
Report Date 06/12/19

SURGICAL PATHOLOGY REPORT

Intramural Fibroid

DIAGNOSIS

LEIOMYOMA

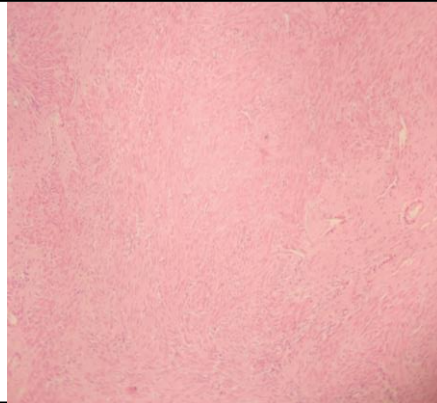

SPECIMEN

Intramural Fibroid

GROSS

Received 3.2x2.8 cm long grayish white tissue piece.

Microscopy

1. Section examined shows interlacing muscle bundles.
2. No granuloma seen.
3. No malignant cells seen.

Note : All biopsy specimen will be stored for 15 (fifteen)days, block and slides for 5(five) years only from the time of receipt at the laboratory. No request ,for any of the above ,will be entertained after the due date.

Reference

- i) Rosai and Ackerman's Surgical Pathology.
- ii) Modern Surgical Pathology.


Gulshan Yadav, MD
Consultant Pathologist