

Patient Name	Mrs. NIRMALA	Client Name	Civil Hospital Sec-10	Specimen Received	02/12/19
Age/Sex	45YRS/F			Specimen Type	Tissue
Patient ID	011912020087			Collection Date	02/12/19
Specimen ID	MOLQ/B-2272/19			Report Date	06/12/19

SURGICAL PATHOLOGY REPORT

Uterus with Cervix

DIAGNOSIS

LEIOMYOMA

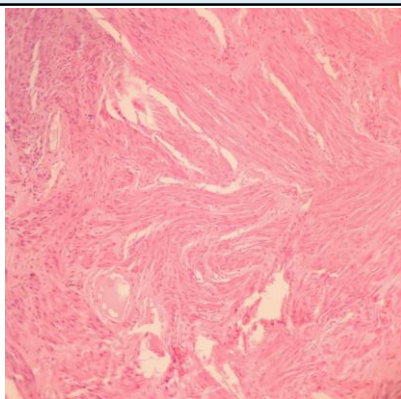

SPECIMEN

Uterus with Cervix

GROSS

Received autolyzed 10x7 cm uterus with cervix.
Cut section shows 1x1 cm fibroid.

Microscopy

Section examined shows

- 1) Endometrium with atrophic changes
- 2) Myometrium is unremarkable
- 3) Cervix with mononuclear inflammatory cells
- 4) Fibroid with interlacing muscle bundles

Note : All biopsy specimen will be stored for 15 (fifteen) days, block and slides for 5 (five) years only from the time of receipt at the laboratory. No request, for any of the above, will be entertained after the due date.

Reference

- i) Rosai and Ackerman's Surgical Pathology.
- ii) Modern Surgical Pathology.

Gulshan Yadav, MD
Consultant Pathologist