

Patient Name	Mrs. SUDESH	Client Name	North Delhi Diagnostic	Specimen Received	02/12/19
Age/Sex	50YRS/F			Specimen Type	Tissue
Patient ID	011912020080			Collection Date	02/12/19
Specimen ID	MOLQ/B-2271/19			Report Date	06/12/19

SURGICAL PATHOLOGY REPORT

Excision biopsy (Forearm)

DIAGNOSIS

LIPOMA

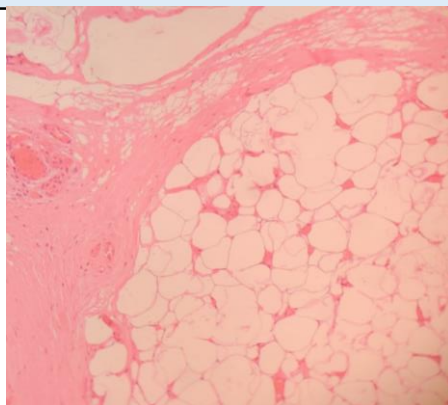

SPECIMEN

Excision biopsy (Forearm)

GROSS

Received 0.5x0.5 cm grayish white tissue piece.

Microscopy

1. Section examined shows mature adipose cells and fibrocollagenous tissue with few inflammatory cells.
2. No granuloma seen.
3. No malignant cells seen.

Note : All biopsy specimen will be stored for 15 (fifteen) days, block and slides for 5 (five) years only from the time of receipt at the laboratory. No request, for any of the above, will be entertained after the due date.

Reference

- i) Rosai and Ackerman's Surgical Pathology.
- ii) Modern Surgical Pathology.

Gulshan Yadav, MD
Consultant Pathologist