

Patient Name	Ms. VANDANA	Client Name	Goyal Nursing Home, Palwal	Specimen Received	01/12/19
Age/Sex	35YRS/F			Specimen Type	Tissue
Patient ID	011912010179			Collection Date	01/12/19
Specimen ID	MOLQ/B-2268/19			Report Date	05/12/19

SURGICAL PATHOLOGY REPORT

Lipoma

DIAGNOSIS

LIPOMA

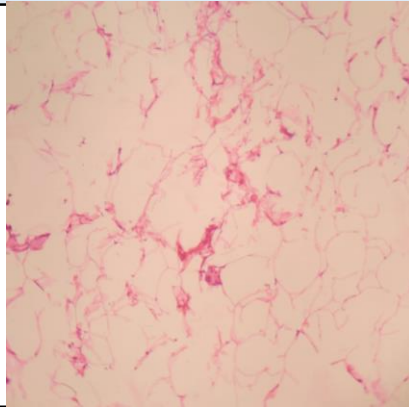

SPECIMEN

Lipoma

GROSS

Received 4x3cm yellowish white tissue piece.

Microscopy

1. Section examined shows mature adipose cells with fibrocollagenous tissue and blood vessels and few inflammatory cells .
2. No granuloma seen .
3. No malignant cells seen.

Note : All biopsy specimen will be stored for 15 (fifteen)days, block and slides for 5(five) years only from the time of receipt at the laboratory. No request ,for any of the above ,will be entertained after the due date.

Reference

- i) Rosai and Ackerman's Surgical Pathology.
- ii) Modern Surgical Pathology.


Gulshan Yadav, MD
Consultant Pathologist