

Patient Name Mr. SURESH
Age/Sex 53YRS/M
Patient ID 011912010046
Specimen ID MOLQ/B-2265/19

Client Name Vedic Hospital

Specimen Received 01/12/19
Specimen Type Tissue
Collection Date 01/12/19
Report Date 05/12/19

SURGICAL PATHOLOGY REPORT

Fistula (Anorectal region)

DIAGNOSIS

NON SPECIFIC INFLAMMATION

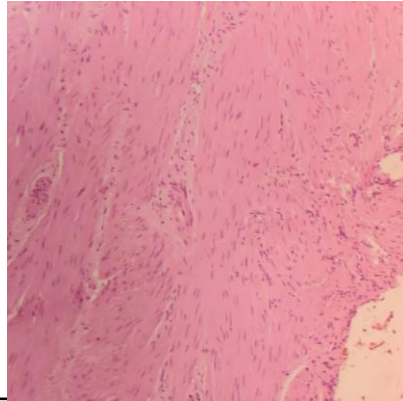

SPECIMEN

Fistula (Anorectal region)

GROSS

Received 5x2cm grayish white tissue piece with track.

Microscopy

1. Section examined shows fibrocollagenous tissue, muscles bundle with mature adipose cells with blood vessels and inflammatory cells.
2. No granuloma seen. No malignant cells seen.

Note : All biopsy specimen will be stored for 15 (fifteen)days, block and slides for 5(five) years only from the time of receipt at the laboratory. No request ,for any of the above ,will be entertained after the due date.

Reference

- i) Rosai and Ackerman's Surgical Pathology.
- ii) Modern Surgical Pathology.


Gulshan Yadav, MD
Consultant Pathologist