

**Patient Name** Ms. MAYA  
**Age/Sex** 50YRS/F  
**Patient ID** 011911300197  
**Specimen ID** MOLQ/B-2260/19

**Client Name** Civil Hospital Sec-10

**Specimen Received** 30/11/19  
**Specimen Type** Tissue  
**Collection Date** 30/11/19  
**Report Date** 04/12/19

## SURGICAL PATHOLOGY REPORT

### Gall Bladder

#### DIAGNOSIS

**CHOLECYSTITIS AND CHOLELITHIASIS.**

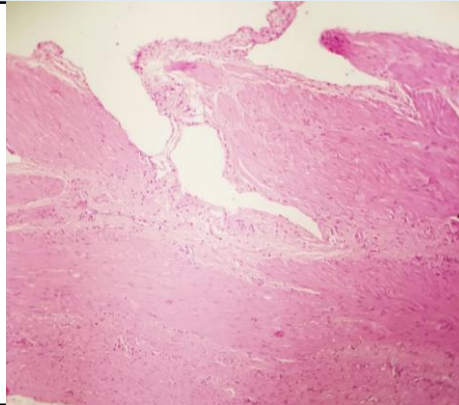

#### SPECIMEN

Gall Bladder

#### GROSS

Received 4X3.5 cm long gall bladder already cut open with stones.

#### Microscopy

1. Section examined shows ulcerative mucosa and Rokitansky-Aschoff sinuses (irregularly shaped tubular structures lined by cuboidal lining epithelium with round to oval nucleus) with fibrocollagenous tissue and inflammatory cells (lymphocytes).

**Note :** All biopsy specimen will be stored for 15 (fifteen) days, block and slides for 5 (five) years only from the time of receipt at the laboratory. No request, for any of the above, will be entertained after the due date.

#### Reference

- i) Rosai and Ackerman's Surgical Pathology.
- ii) Modern Surgical Pathology.

  
**Gulshan Yadav, MD**  
Consultant Pathologist