

Patient Name	Mr. NAZIR AH	Client Name	Faith Clinical Laboratory	Specimen Received	28/11/19
Age/Sex	37YRS/M		Jammu & Kashmir	Specimen Type	Tissue
Patient ID	011911280277			Collection Date	28/11/19
Specimen ID	MOLQ/B-2250/19			Report Date	03/12/19

SURGICAL PATHOLOGY REPORT

Lipoma (Left side neck)

DIAGNOSIS

FIBRO LIPOMA

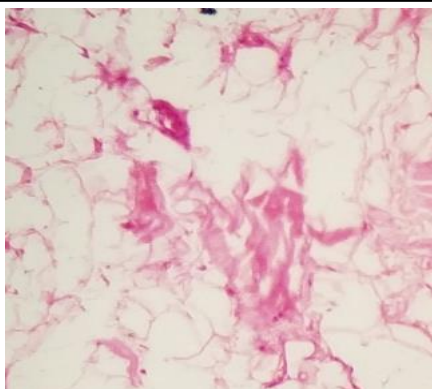

SPECIMEN

Lipoma (Left side neck)

GROSS

Received 3x2cm grayish white tissue piece.

Microscopy

Section examined shows mature adipose cells with fibrocollagenous tissue and blood vessels
No granuloma seen. No malignant cells seen.

Note : All biopsy specimen will be stored for 15 (fifteen) days, block and slides for 5 (five) years only from the time of receipt at the laboratory. No request ,for any of the above ,will be entertained after the due date.

Reference

- i) Rosai and Ackerman's Surgical Pathology.
- ii) Modern Surgical Pathology.

Gulshan Yadav, MD
Consultant Pathologist