

Patient Name	Mrs. MALTI DEVI	Client Name	Civil Hospital Sec-10	Specimen Received	26/11/19
Age/Sex	70YRS/F			Specimen Type	Tissue
Patient ID	011911260193			Collection Date	26/11/19
Specimen ID	MOLQ/B-2231/19			Report Date	30/11/19

SURGICAL PATHOLOGY REPORT

Uterus with Cervix

DIAGNOSIS

LIEOMAYOMA

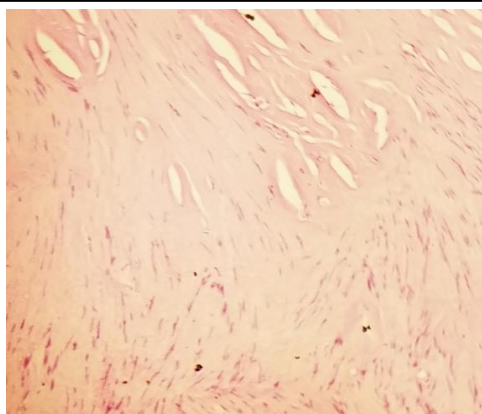

SPECIMEN

Uterus with Cervix

GROSS

Received 7x3cm uterus with cervix with bilateral adnexa. Ovary size 9x7 cm, 3x5 cm.(ovary shows uniloculated cyst)cut section shows 2x3 cm fibroid.

Microscopy

Section examined shows

- 1)Endometrium with atrophic endometrium
- 2)Myometrium unremarkable
- 3)Cervix with mononuclear inflammatory cells
- 4)Ovary with hemorrhagic cyst and tube unremarkable
- 5)Other ovary with simple cyst and tube unremarkable
- 6)Fibroid with interlacing muscle bundle

Note : All biopsy specimen will be stored for 15 (fifteen)days, block and slides for 5(five) years only from the time of receipt at the laboratory. No request ,for any of the above ,will be entertained after the due date.

Reference

- i) Rosai and Ackerman's Surgical Pathology.
- ii) Modern Surgical Pathology.

Gulshan Yadav, MD
Consultant Pathologist