

Patient Name	Mr. SURESH	Client Name	Goyal Nursing Home, Palwal	Specimen Received	26/11/19
Age/Sex	34YRS/M			Specimen Type	Tissue
Patient ID	011911260304			Collection Date	26/11/19
Specimen ID	MOLQ/B-2233/19			Report Date	28/11/19

SURGICAL PATHOLOGY REPORT

Cyst From Scalp

DIAGNOSIS

BENIGN CYSTIC LESION

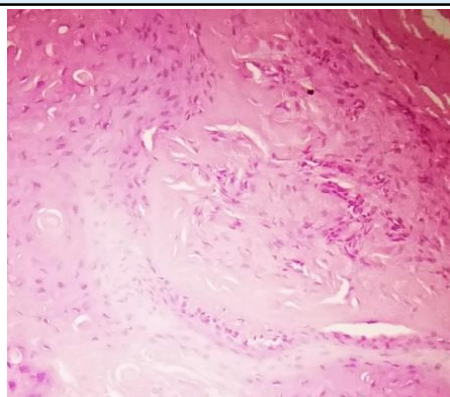

SPECIMEN

Cyst From Scalp

GROSS

Received 0.5x0.5cm greyish white tissue piece.

Microscopy

Section examined shows squamous lining epithelial cells with Hyperkeratosis and parakeratosis with Calcification.

No granuloma seen. No malignant cells seen.

Note : All biopsy specimen will be stored for 15 (fifteen)days, block and slides for 5(five) years only from the time of receipt at the laboratory. No request ,for any of the above ,will be entertained after the due date.

Reference

- i) Rosai and Ackerman's Surgical Pathology.
- ii) Modern Surgical Pathology.

Gulshan Yadav, MD
Consultant Pathologist