

Patient Name	Mrs. YASMIN	Client Name	SBS Diagnostic Centre	Specimen Received	21/11/19
Age/Sex	36YRS/F			Specimen Type	Tissue
Patient ID	011911210377			Collection Date	21/11/19
Specimen ID	MOLQ/B-2202/19			Report Date	26/11/19

SURGICAL PATHOLOGY REPORT

Uterus with Cervix with Right Ovary

DIAGNOSIS

CHRONIC CERVICITIS

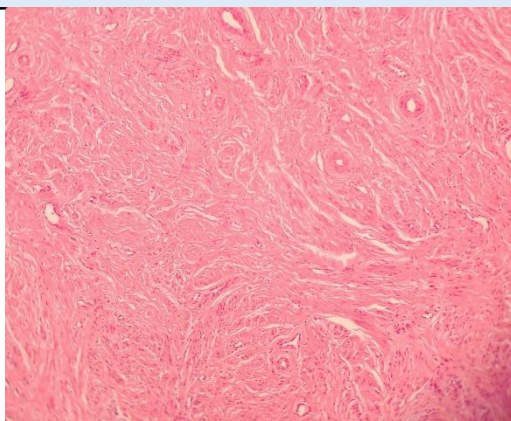

SPECIMEN

Uterus with Cervix with Right Ovary

GROSS

Received 8.5x5.9 cm uterus with cervix with Unilateral adnexa. Ovary size 3.5x2.2cm.

Microscopy

Section examined shows

- 1) Endometrium with proliferative phase
- 2) Myometrium with superficial adenomyosis
- 3) Cervix with mononuclear inflammatory cells
- 4) Ovary and tube unremarkable

Note : All biopsy specimen will be stored for 15 (fifteen) days, block and slides for 5 (five) years only from the time of receipt at the laboratory. No request, for any of the above, will be entertained after the due date.

Reference

- i) Rosai and Ackerman's Surgical Pathology.
- ii) Modern Surgical Pathology.

Gulshan Yadav, MD
Consultant Pathologist