

Patient Name	Mr. VIKRAM	Client Name	Civil Hospital Sec-10	Specimen Received	22/11/19
Age/Sex	27YRS/M			Specimen Type	Tissue
Patient ID	011911220197			Collection Date	22/11/19
Specimen ID	MOLQ/B-2203/19			Report Date	25/11/19

SURGICAL PATHOLOGY REPORT

Lipoma (Site not mentioned)

DIAGNOSIS

LIPOMA

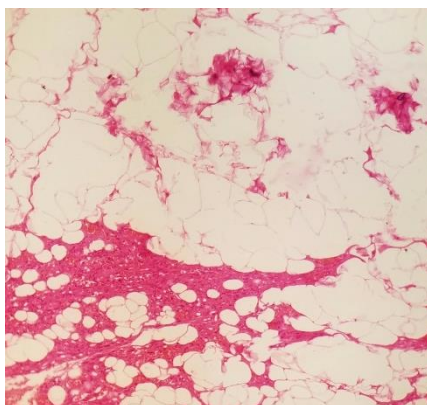

SPECIMEN

Lipoma (Site not mentioned)

GROSS

Received 2x2 cm grayish white tissue piece.

Microscopy

1. Section examined shows mature adipose cells with few inflammatory cells.
2. No granuloma seen. No malignant cells seen.

Note : All biopsy specimen will be stored for 15 (fifteen) days, block and slides for 5 (five) years only from the time of receipt at the laboratory. No request, for any of the above, will be entertained after the due date.

Reference

- i) Rosai and Ackerman's Surgical Pathology.
- ii) Modern Surgical Pathology.



Gulshan Yadav, MD
Consultant Pathologist