

Patient Name	Mr. HARI SINGH	Client Name	Pushpanjali Hospital	Specimen Received	19/11/19
Age/Sex	93YRS/M	(Rewari)		Specimen Type	Tissue
Patient ID	011911190237			Collection Date	19/11/19
Specimen ID	MOLQ/B-2187/19			Report Date	22/11/19

SURGICAL PATHOLOGY REPORT

TURP Chips

DIAGNOSIS

BENIGN PROSTATIC HYPERPLASIA



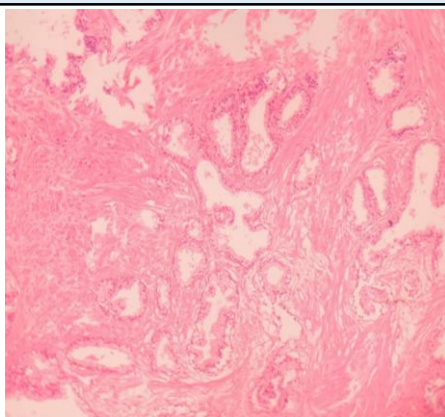

SPECIMEN

TURP Chips

GROSS

Received multiple grayish white tissue piece, 5x5 cm in aggregate.

Microscopy

1. Section examined shows bilayered prostatic glands with columnar lining epithelium and with small round to oval nucleus surrounded by large number of fibrocollagenous tissue and mononuclear inflammatory cell.
2. No granuloma seen.
3. No malignant cells seen.

Note : All biopsy specimen will be stored for 15 (fifteen)days, block and slides for 5(five) years only from the time of receipt at the laboratory. No request ,for any of the above ,will be entertained after the due date.

Reference

- i) Rosai and Ackerman's Surgical Pathology.
- ii) Modern Surgical Pathology.

Gulshan Yadav, MD
Consultant Pathologist