

<b>Patient Name</b>	Mr. VINOD	<b>Client Name</b>	Shri Balaji Multispeciality Hospital-Gurgaon	<b>Specimen Received</b>	17/11/19
<b>Age/Sex</b>	30YRS/M			<b>Specimen Type</b>	Tissue
<b>Patient ID</b>	011911170087			<b>Collection Date</b>	17/11/19
<b>Specimen ID</b>	MOLQ/B-2176/19			<b>Report Date</b>	21/11/19

## SURGICAL PATHOLOGY REPORT

### Sebaceous Cyst (Upper Back)

#### DIAGNOSIS

#### SEBACEOUS CYST



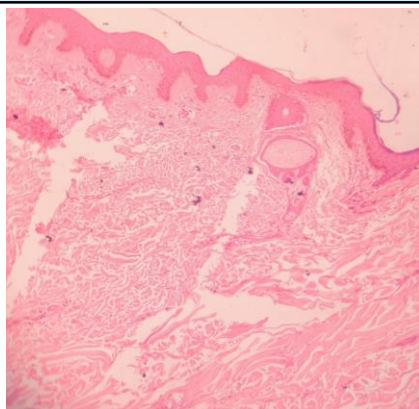

#### **SPECIMEN**

Sebaceous Cyst (Upper Back)

#### **GROSS**

Received 2.2x1.6 cm grayish white tissue piece with skin attached. Cut section shows necrotic material.

#### **Microscopy**

1. Section examined shows squamous lining epithelium with round to oval nucleus with keratin flakes and hyperkeratosis.
2. Deeper tissue shows fibrocollageneous tissue and blood vessels.
3. No granuloma seen. No malignant cells seen.

**Note :** All biopsy specimen will be stored for 15 (fifteen)days, block and slides for 5(five) years only from the time of receipt at the laboratory. No request ,for any of the above ,will be entertained after the due date.

#### **Reference**

- i) Rosai and Ackerman's Surgical Pathology.
- ii) Modern Surgical Pathology.

**Gulshan Yadav, MD**  
Consultant Pathologist