

Patient Name	Mrs. GAYATRI	Client Name	Kriti Hospital	Specimen Received	14/11/19
Age/Sex	19YRS/F			Specimen Type	Tissue
Patient ID	011911140065			Collection Date	14/11/19
Specimen ID	MOLQ/B-2148/19			Report Date	21/11/19

SURGICAL PATHOLOGY REPORT

? Tubo-ovarian mass ? Ovarian Cyst

DIAGNOSIS

GRANULOMATOUS REACTION (TUBERCULAR PATHOLOGY) WITH HEMORRHAGIC CYST.

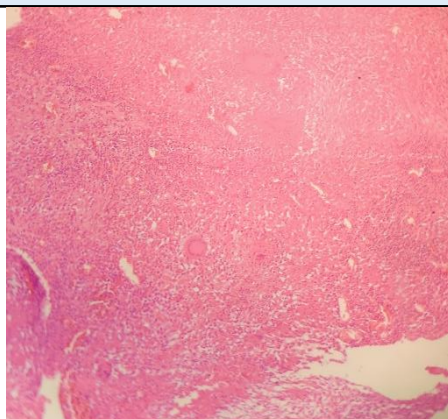

SPECIMEN

? Tubo-ovarian mass ? Ovarian Cyst

GROSS

Container I: Received 4x4.5 cm greyish white tissue piece labeled as Left Side.

Container II: Received 5.3x4 cm greyish white tissue piece, few areas shows cystic changes filled with clear

Microscopy

1. Section examined shows lining epithelium with cuboidal cells having round to oval nucleus, large number of epithelioid cell granuloma with multinucleated giant cells and necrosis.
2. Section also shows large number of RBCs.
3. No granuloma seen. No malignant cells seen.

Note : All biopsy specimen will be stored for 15 (fifteen) days, block and slides for 5 (five) years only from the time of receipt at the laboratory. No request, for any of the above, will be entertained after the due date.

Reference

- i) Rosai and Ackerman's Surgical Pathology.
- ii) Modern Surgical Pathology.

Gulshan Yadav, MD
Consultant Pathologist