

Patient Name	Mr. M. YOUSAF BUDROO	Specimen Received	15/11/19
Age/Sex	68YRS/M	Specimen Type	Tissue
Patient ID	011911150054	Client Name	Yaripora Patient Care
Specimen ID	MOLQ/B-2156/19	Clinical Lab,	Jammu & Kashmir
		Collection Date	15/11/19
		Report Date	20/11/19

SURGICAL PATHOLOGY REPORT

Nodular Swelling Right Forehead

DIAGNOSIS

SUGGESTIVE OF BENIGN MESENCHYMAL LESION

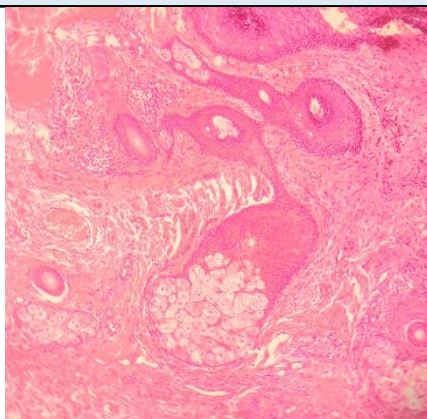

SPECIMEN

Nodular Swelling Right Forehead

GROSS

Received 1x1 cm grayish white tissue piece.

Microscopy

1. Section examined shows squamous lining epithelium with round to oval nucleus. Deeper tissue shows fibrocollagenous tissue, glands, hair follicles and large number of blood vessels surrounded by inflammatory cells.
2. No granuloma seen.
3. No malignant cells seen.

Note : All biopsy specimen will be stored for 15 (fifteen)days, block and slides for 5(five) years only from the time of receipt at the laboratory. No request ,for any of the above ,will be entertained after the due date.

Reference

- i) Rosai and Ackerman's Surgical Pathology.
- ii) Modern Surgical Pathology.

Gulshan Yadav, MD
Consultant Pathologist