

Patient Name	Miss. SARIKA	Client Name	Health Point Diagnostics	Specimen Received	13/11/19
Age/Sex	19 YRS/F			Specimen Type	Tissue
Patient ID	011911130125			Collection Date	13/11/19
Specimen ID	MOLQ/B-2140/19			Report Date	19/11/19

SURGICAL PATHOLOGY REPORT

Right Breast Lump

DIAGNOSIS

BENIGN BREAST LESION.

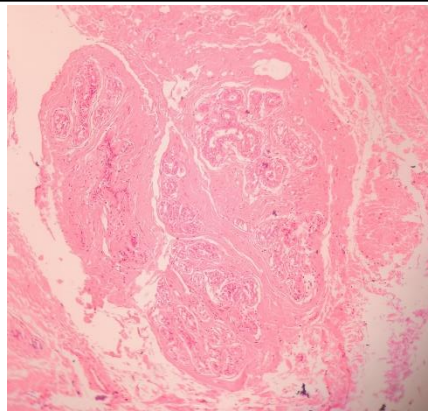

SPECIMEN

Right Breast Lump

GROSS

Received two greyish white tissue piece measuring 3x2 cm, 1x1 cm.

Microscopy

1. Section examined shows ducts with cuboidal epithelium with small round nucleus with few cystically dilated ducts surrounded by fibro collagenous tissue.
2. No granuloma seen.
3. No malignant cells seen.

Note : All biopsy specimen will be stored for 15 (fifteen)days, block and slides for 5(five) years only from the time of receipt at the laboratory. No request ,for any of the above ,will be entertained after the due date.

Reference

- i) Rosai and Ackerman's Surgical Pathology.
- ii) Modern Surgical Pathology.



Gulshan Yadav, MD
Consultant Pathologist