Patient Name	Mrs. POOJA	Client Name Vedic Hospital	Specimen Received	13/11/19
Age/Sex	32`YRS/F		Specimen Type	Tissue
Patient ID	011911130077		Collection Date	13/11/19
Specimen ID	MOLQ/B-2139/19		Report Date	19/11/19

SURGICAL PATHOLOGY REPORT

Large Ovarian Cyst (Side not mentioned)

DIAGNOSIS

HEMORRHAGIC CYST (OVARY).

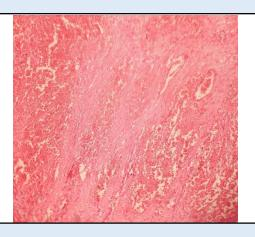

SPECIMEN

Large Ovarian Cyst (Side not mentioned)

GROSS

Received 12.1x10 cm ovarian cyst with tube (with paratubal cyst). Cut section two locules with blood clot.

Microscopy

- Section examined shows ovarian tissue with large number of RBCs, cystic lining epithelium with cuboidcal cells having round to oval nucleus and areas of calcifications.
 No granuloma seen. No malignant cells seen.
- 2. Tube is unremarkable.

Note: All biopsy specimen will be stored for 15 (fifteen)days, block and slides for 5(five) years only from the time of receipt at the laboratory. No request ,for any of the above ,will be entertained after the due date.

Reference

- i) Rosai and Ackerman's Surgical Pathology.
- ii) Modern Surgical Pathology.

Gulshan Yadav, MD Consultant Pathologist

Report generated at MolQ Laboratory, Gurgaon