

Patient Name	Ms. NANDA SODHANI	Client Name	Asha Multispeciality Clinic,	Specimen Received	11/11/19
Age/Sex	28 Years/Female		Gurgaon	Specimen Type	Tissue
Patient ID	011911110163			Collection Date	11/11/19
Specimen ID	MOLQ/B-2126/19			Report Date	18/11/19

SURGICAL PATHOLOGY REPORT

Infraclavicular Infective Cyst

DIAGNOSIS

INFECTIVE CYSTIC LESION

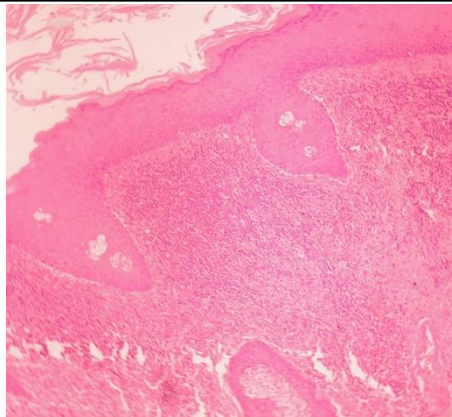

SPECIMEN

Infraclavicular Infective Cyst

GROSS

Received 1x1 cm grayish white tissue piece.

Microscopy

1. Section examined shows squamous lining epithelium with hyperkeratosis and keratin flakes.
2. Deeper tissue shows fibrocollagenous tissue, blood vessels and large number of inflammatory cells (polymorphs, lymphocytes and histiocytes).
3. No granuloma seen. No malignant cells seen.

Note : All biopsy specimen will be stored for 15 (fifteen)days, block and slides for 5(five) years only from the time of receipt at the laboratory. No request ,for any of the above ,will be entertained after the due date.

Reference

- i) Rosai and Ackerman's Surgical Pathology.
- ii) Modern Surgical Pathology.



Gulshan Yadav, MD
Consultant Pathologist