

Patient Name	Ms. JYOTI	Client Name	Civil Hospital Sec-10, Gurgaon	Specimen Received	08-Nov-2019
Age/Sex	35 Years/Female			Specimen Type	Tissue
Patient ID	011911080188			Collection Date	08-Nov-2019
Specimen ID	MOLQ/B-2105/19			Report Date	14-Nov-2019

SURGICAL PATHOLOGY REPORT

Left Ovarian Cyst

DIAGNOSIS

HEMORRHAGIC CYST (LEFT OVARY)

ADVISED: Kindly, co-relate with Ca 125 findings and Radiological findings.



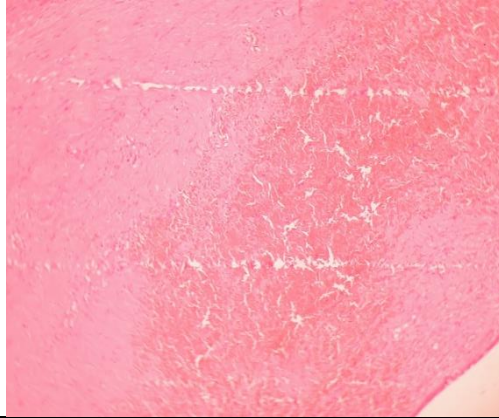

SPECIMEN

Left Ovarian Cyst

GROSS

Received 8x7 cm uniloculated cystic tissue piece already cut open.

Microscopy

1. Section examined shows columnar lining epithelium with round to oval nucleus, surrounded by ovarian tissue and large number of RBCs.
2. No granuloma seen. No malignant cells seen.

Note : All biopsy specimen will be stored for 15 (fifteen)days, block and slides for 5(five) years only from the time of receipt at the laboratory. No request ,for any of the above ,will be entertained after the due date.

Reference

- i) Rosai and Ackerman's Surgical Pathology.
- ii) Modern Surgical Pathology.

Gulshan Yadav, MD
Consultant Pathologist