

Patient Name	Mrs. AFROOZA	Client Name	Faith Clinical Laboratory	Specimen Received	06/11/19
Age/Sex	40 YRS/F		Jammu & Kashmir	Specimen Type	Tissue
Patient ID	011911060290			Collection Date	06/11/19
Specimen ID	MOLQ/B-2100/19			Report Date	13/11/19

SURGICAL PATHOLOGY REPORT

Hemorrhoids

DIAGNOSIS

HEMORROIDS

(Consensus with clinical findings).

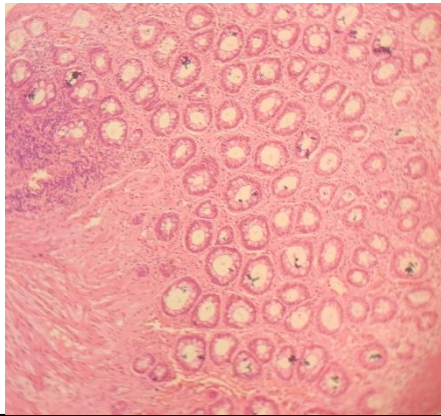

SPECIMEN

Hemorrhoids

GROSS

Received multiple greyish white tissue piece measuring 2.5x2.5 cm in aggregate.

Microscopy

1. Section examined shows submucosal glands, fibro collagenous tissue with blood vessels.
2. No granuloma and no malignant cells seen.

Note : All biopsy specimen will be stored for 15 (fifteen) days, block and slides for 5 (five) years only from the time of receipt at the laboratory. No request, for any of the above, will be entertained after the due date.

Reference

- i) Rosai and Ackerman's Surgical Pathology.
- ii) Modern Surgical Pathology.


Gulshan Yadav, MD
Consultant Pathologist