

Patient Name	Mr. GYASHI LAL	Client Name	Cygnus SuperSpeciality	Specimen Received	05-Nov-19
Age/Sex	58 Years/Male		Hospital, Rewari	Specimen Type	Tissue
Patient ID	011911050315			Collection Date	05-Nov-19
Specimen ID	MOLQ/B-2092/19			Report Date	12-Nov-19

SURGICAL PATHOLOGY REPORT

Big toe discoloration.

DIAGNOSIS

Infective Lesion.

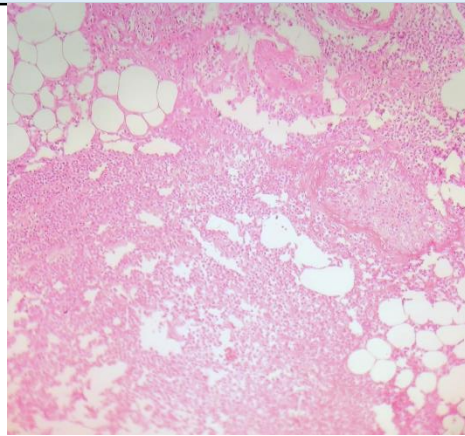

SPECIMEN

Big toe discoloration.

GROSS

Received 4.8x2.8 cm long grayish white tissue piece.

Microscopy

1. Section examined shows fibro collagenous tissue mature adipose cells inflammatory cells (Lymphocytes, Polymorphs) with necrosis.
2. No granuloma and no malignant cells seen.

Note : All biopsy specimen will be stored for 15 (fifteen)days, block and slides for 5(five) years only from the time of receipt at the laboratory. No request ,for any of the above ,will be entertained after the due date.

Reference

- i) Rosai and Ackerman's Surgical Pathology.
- ii) Modern Surgical Pathology.

Gulshan Yadav, MD
Consultant Pathologist