

Patient Name	Mrs. JAIMATI	Client Name	Aravali Hospital	Specimen Received	05-Nov-19
Age/Sex	45 Years/Female			Specimen Type	Tissue
Patient ID	011911050071			Collection Date	05-Nov-19
Specimen ID	MOLQ/B-2090/19			Report Date	12-Nov-19

SURGICAL PATHOLOGY REPORT

Uterus with Cervix

DIAGNOSIS

Leiomyoma.

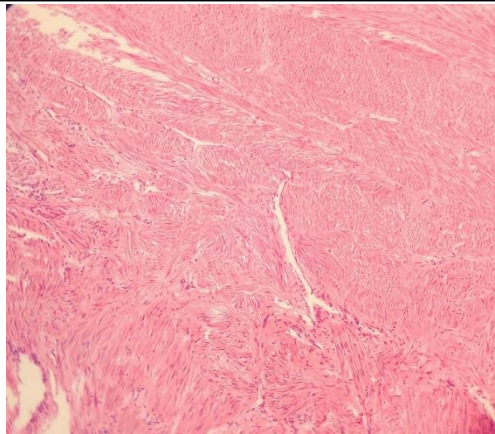

SPECIMEN

Uterus with Cervix

Microscopy

Section examined shows

- 1) Endometrium with proliferative phase
- 2) Myometrium with muscle bundles
- 3) Cervix with mononuclear inflammatory cells
- 4) Ovary with simple and tube unremarkable
- 5) Other ovary with simple and tube unremarkable.
- 6) Fibroid with interlacing muscle bundles.

Note : All biopsy specimen will be stored for 15 (fifteen) days, block and slides for 5 (five) years only from the time of receipt at the laboratory. No request, for any of the above, will be entertained after the due date.

Reference

- i) Rosai and Ackerman's Surgical Pathology.
- ii) Modern Surgical Pathology.

Gulshan Yadav, MD
Consultant Pathologist