

Patient Name	Mr. JAI PRAKASH MISHRA	Client Name	Lifeaid Wellness Centre	Specimen Received	04-Nov-19
Age/Sex	42 Years/Male			Specimen Type	Tissue
Patient ID	011911040354			Collection Date	04-Nov-19
Specimen ID	MOLQ/B-2085/19			Report Date	10-Nov-19

SURGICAL PATHOLOGY REPORT

Gall Bladder

DIAGNOSIS

CHOLECYSTITIS AND CHOLELITHIASIS.



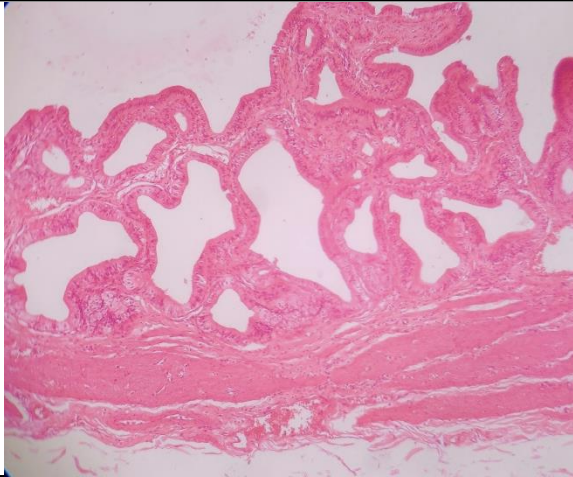

SPECIMEN

Gall Bladder

GROSS

Received 7x3 cm long gall bladder already cut open wall thickness 0.8mm with stones.

Microscopy

- Section examined shows ulcerative mucosa and Rokitansky-Aschoff sinuses (irregularly shaped tubular structures lined by cuboidal lining epithelium with round to oval nucleus) with fibro collagenous tissue and inflammatory cells (lymphocytes).

Note : All biopsy specimen will be stored for 15 (fifteen) days, block and slides for 5 (five) years only from the time of receipt at the laboratory. No request, for any of the above, will be entertained after the due date.

Reference

- Rosai and Ackerman's Surgical Pathology.
- Modern Surgical Pathology.

Gulshan Yadav, MD
Consultant Pathologist