

<b>Patient Name</b>	Ms. FANCY JAN/KHREW	<b>Client Name</b>	A-One Collection Centre, Jammu & Kashmir	<b>Specimen Received</b>	02/11/19
<b>Age/Sex</b>	27 YRS/F			<b>Specimen Type</b>	Tissue
<b>\Patient ID</b>	041911010022			<b>Collection Date</b>	02/11/19
<b>Specimen ID</b>	MOLQ/B-2064/19			<b>Report Date</b>	08/11/19

## SURGICAL PATHOLOGY REPORT

### Right Ovarian Cyst

#### DIAGNOSIS

#### Dermoid Cyst

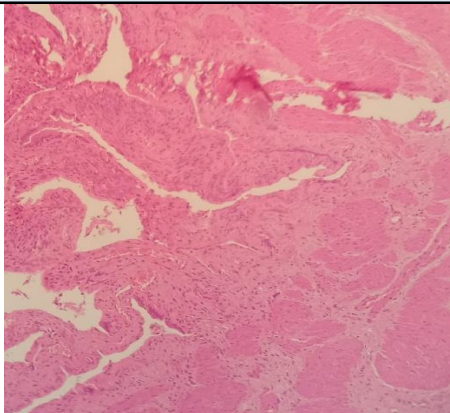

#### SPECIMEN

Right Ovarian Cyst

#### GROSS

Received 4x4.1 cm grayish white tissue piece. Cut section shows Cheesy material and hair.

#### Microscopy

Section examined shows fibro collagenous tissue, blood vessels, mature adipose cells and inflammatory cells. No granuloma and no malignant cells seen.

**Note :** All biopsy specimen will be stored for 15 (fifteen)days, block and slides for 5(five) years only from the time of receipt at the laboratory. No request ,for any of the above ,will be entertained after the due date.

#### Reference

- i) Rosai and Ackerman's Surgical Pathology.
- ii) Modern Surgical Pathology.

**Gulshan Yadav, MD**  
Consultant Pathologist