

Patient Name	Ms. FANCY JAN/KHREW	Client Name	A-One Collection Centre, Jammu & Kashmir	Specimen Received	02/11/19
Age/Sex	27 YRS/F			Specimen Type	Tissue
\Patient ID	041911010022			Collection Date	02/11/19
Specimen ID	MOLQ/B-2064/19			Report Date	07/11/19

SURGICAL PATHOLOGY REPORT

Right Ovarian Cyst

DIAGNOSIS

Dermoid Cyst

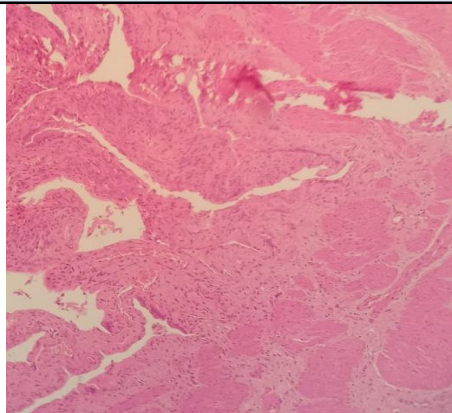

SPECIMEN

Right Ovarian Cyst

GROSS

Received 4x4.1 cm grayish white tissue piece. Cut section shows Cheese material and hair.

Microscopy

Section examined shows fibro collagenous tissue, Blood vessels mature adipose cells inflammatory cells. No granuloma and no malignant cells seen.

Note : All biopsy specimen will be stored for 15 (fifteen)days, block and slides for 5(five) years only from the time of receipt at the laboratory. No request ,for any of the above ,will be entertained after the due date.

Reference

- i) Rosai and Ackerman's Surgical Pathology.
- ii) Modern Surgical Pathology.

Gulshan Yadav, MD
Consultant Pathologist