

<b>Patient Name</b>	Mr. SHYAM SINGH	<b>Client Name</b>	Civil Hospital Sec-10	<b>Specimen Received</b>	31/10/19
<b>Age/Sex</b>	42 YRS/M			<b>Specimen Type</b>	Tissue
<b>Patient ID</b>	011910310308			<b>Collection Date</b>	31/10/19
<b>Specimen ID</b>	MOLQ/B-2055/19			<b>Report Date</b>	05/11/19

## SURGICAL PATHOLOGY REPORT

### Dermoid Cyst

#### DIAGNOSIS

#### Dermoid Cyst

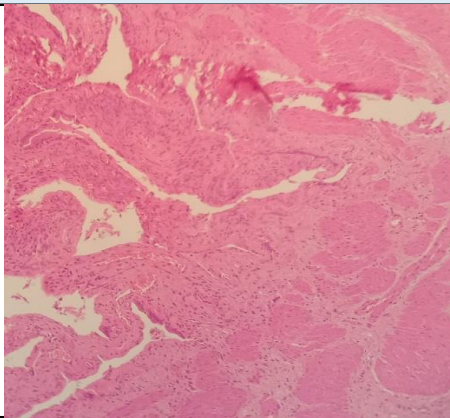

#### **SPECIMEN**

Dermoid Cyst

#### **GROSS**

Received 5x3 cm grayish white tissue piece.

#### **Microscopy**

Section examined shows fibro collagenous tissue, Blood vessels mature adipose cells inflammatory cells. No granuloma and no malignant cells seen.

**Note :** All biopsy specimen will be stored for 15 (fifteen)days, block and slides for 5(five) years only from the time of receipt at the laboratory. No request ,for any of the above ,will be entertained after the due date.

#### **Reference**

- i) Rosai and Ackerman's Surgical Pathology.
- ii) Modern Surgical Pathology.

**Gulshan Yadav, MD**  
Consultant Pathologist