

Patient Name	Mrs. SUNITA	Client Name	Pushpanjali Hospital	Specimen Received	31/10/19
Age/Sex	49 YRS/F	(Rewari)		Specimen Type	Tissue
Patient ID	011910310267			Collection Date	31/10/19
Specimen ID	MOLQ/B-2054/19			Report Date	05/11/19

SURGICAL PATHOLOGY REPORT

Cervical Biopsy

DIAGNOSIS

Kindly Co-relate Clinically

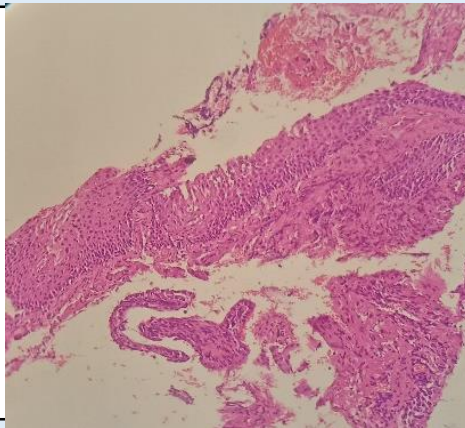

SPECIMEN

Cervical Biopsy

GROSS

Received multiple grayish white tissue piece.

Microscopy

Paucicellular section examined shows autolytic changes with broken Endometrial glands small round nucleus surrounded by fibro collagenous tissue and inflammatory cells. No granuloma and no malignant cells seen.

Note : All biopsy specimen will be stored for 15 (fifteen)days, block and slides for 5(five) years only from the time of receipt at the laboratory. No request ,for any of the above ,will be entertained after the due date.

Reference

- i) Rosai and Ackerman's Surgical Pathology.
- ii) Modern Surgical Pathology.


Gulshan Yadav, MD
Consultant Pathologist