

Patient Name	Mrs. PANCHI	Client Name	SRG Hospital, Kotla Vihar	Specimen Received	31/10/19
Age/Sex	40 YRS/F			Specimen Type	Tissue
Patient ID	011910310201			Collection Date	31/10/19
Specimen ID	MOLQ/B-2048/19			Report Date	05/11/19

SURGICAL PATHOLOGY REPORT

Endometrium

DIAGNOSIS

Disordered Proliferative Phase

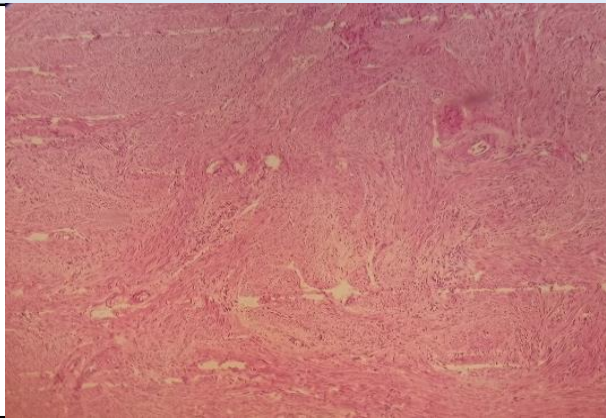

SPECIMEN

Endometrium

GROSS

Received multiple grayish white tissue piece.

Microscopy

Section examined shows small and tortuous endometrial glands with cuboidal to columnar lining epithelium. Stroma shows mononuclear inflammatory cells. No granuloma and no malignant cells seen.

Note : All biopsy specimen will be stored for 15 (fifteen)days, block and slides for 5(five) years only from the time of receipt at the laboratory. No request ,for any of the above ,will be entertained after the due date.

Reference

- i) Rosai and Ackerman's Surgical Pathology.
- ii) Modern Surgical Pathology.

Gulshan Yadav, MD
Consultant Pathologist