

<b>Patient Name</b>	Mrs. PRIYANKA	<b>Client Name</b>	Civil Hospital Sec-10	<b>Specimen Received</b>	24/10/19
<b>Age/Sex</b>	29 YRS/F			<b>Specimen Type</b>	Tissue
<b>Patient ID</b>	011910240248			<b>Collection Date</b>	24/10/19
<b>Specimen ID</b>	MOLQ/B-2021/19			<b>Report Date</b>	28/10/19

## SURGICAL PATHOLOGY REPORT

### Subserosal fibroid

#### DIAGNOSIS

#### Leiomyoma

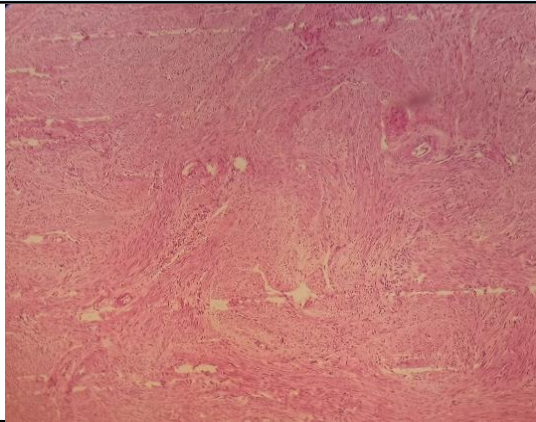

#### SPECIMEN

Subserosal fibroid

#### GROSS

Received 5x4.7 cm long grayish white tissue piece.

#### Microscopy

Section examined shows interlacing muscle bundles.  
No granuloma and no malignant cells seen .

**Note :** All biopsy specimen will be stored for 15 (fifteen) days, block and slides for 5 (five) years only from the time of receipt at the laboratory. No request , for any of the above , will be entertained after the due date.

#### Reference

- i) Rosai and Ackerman's Surgical Pathology.
- ii) Modern Surgical Pathology.

  
**Gulshan Yadav, MD**  
Consultant Pathologist