Patient Name	Mrs. BHAGYA SHREE	Client Name	Medi Quick Path Lab	Specimen Received	22/10/19
Age/Sex	30 Years/Female			Specimen Type	Tissue
Patient ID	011910220250			Collection Date	22/10/19
Specimen ID	MOLQ/B-2005/19			Report Date	28/10/19

SURGICAL PATHOLOGY REPORT

Left breast lump

DIAGNOSIS

Benign Breast Lesion

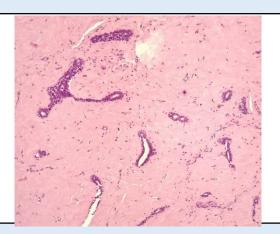

SPECIMEN

Left breast lump

GROSS

Received 4x3.8cm grayish white tissue piece.

Microscopy

Section examined shows ducts with cuboidal epithelium with small round nucleus. Section also shows occ. dialated ducts

surrounded by fibro collagenous tissue.

No granuloma seen. No malignant cells seen.

Note: All biopsy specimen will be stored for 15 (fifteen)days, block and slides for 5(five) years only from the time of receipt at the laboratory. No request ,for any of the above ,will be entertained after the due date.

Reference

- i) Rosai and Ackerman's Surgical Pathology.
- ii) Modern Surgical Pathology.

Gulshan Yadav, MD Consultant Pathologist

Report generated at MolQ Laboratory, Gurgaon