

Patient Name	Mr. RATI RAM	Client Name	Polaris Hospital	Specimen Received	21/10/2019
Age/Sex	51YRS/M			Specimen Type	Tissue
Patient ID	011910210211			Collection Date	21/10/2019
Specimen ID	MOLQ/B-2001/19			Report Date	26/10/2019

SURGICAL PATHOLOGY REPORT

Infected Sebaceous Cyst on right foot.

DIAGNOSIS

Sebaceous Cyst

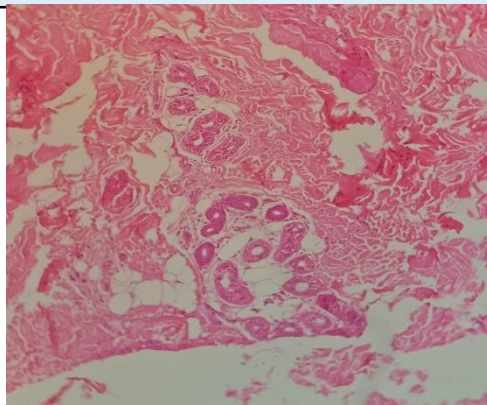

SPECIMEN

Infected Sebaceous Cyst on right foot.

GROSS

Received 3.8x2.6cm grayish white tissue cut section shows cheese material.

Microscopy

Section examined shows squamous lining epithelium with round to oval nucleus with keratosis and Para keratosis, Sebaceous glands and large number of blood vessels, inflammatory cells. NO granuloma and no malignant cells seen.

Note : All biopsy specimen will be stored for 15 (fifteen)days, block and slides for 5(five) years only from the time of receipt at the laboratory. No request ,for any of the above ,will be entertained after the due date.

Reference

- i) Rosai and Ackerman's Surgical Pathology.
- ii) Modern Surgical Pathology.

Gulshan Yadav, MD
Consultant Pathologist