

Patient Name	Mrs. MANJU DEVI	Client Name	Pushpanjali Hospital	Specimen Received	19/10/19
Age/Sex	35 Years/Female	(Rewari)		Specimen Type	Tissue
Patient ID	011910190234			Collection Date	19/10/19
Specimen ID	MOLQ/B-1988/19			Report Date	25/10/19

SURGICAL PATHOLOGY REPORT

Duodenal biopsy

DIAGNOSIS

Non Specific Inflammation

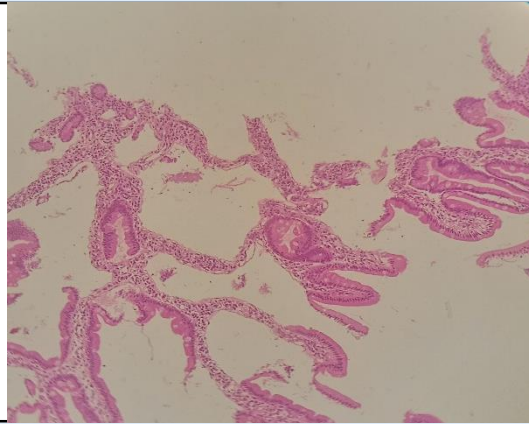

SPECIMEN

Duodenal biopsy

GROSS

Received multiple grayish white tissue piece.

Microscopy

Section examined shows villi with columnar lining epithelium with small round to oval nucleus with submucosal glands and mononuclear inflammatory cells seen. No granuloma and no malignant cells seen.

Note : All biopsy specimen will be stored for 15 (fifteen)days, block and slides for 5(five) years only from the time of receipt at the laboratory. No request ,for any of the above ,will be entertained after the due date.

Reference

- i) Rosai and Ackerman's Surgical Pathology.
- ii) Modern Surgical Pathology.


Gulshan Yadav, MD
Consultant Pathologist