

Patient Name	Mrs. MAMTA	Client Name	Expert Healthcare Centre	Specimen Received	17/10/19
Age/Sex	30 Years/Female			Specimen Type	Tissue
Patient ID	011910170161			Collection Date	17/10/19
Specimen ID	MOLQ/B-1977/19			Report Date	22/10/19

SURGICAL PATHOLOGY REPORT Right Scapula

DIAGNOSIS

Non-Specific Inflammation.

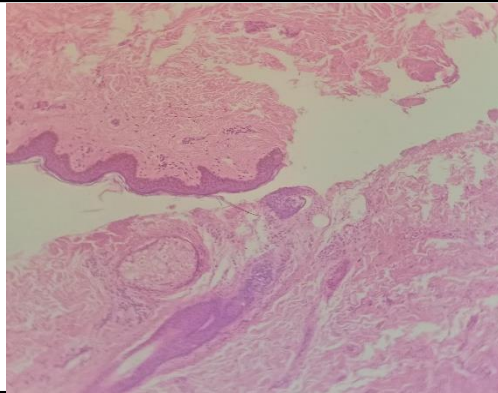

SPECIMEN

Right Scapula

GROSS

Received multiple grayish white tissue piece, 2x1.4 cm in aggregate.

Microscopy

Section examined shows squamous lining epithelium small round nucleus. Deeper tissue shows fibrocollagenous cells, blood vessels and inflammatory cells. No granuloma and no malignant cells seen.

Note : All biopsy specimen will be stored for 15 (fifteen) days, block and slides for 5 (five) years only from the time of receipt at the laboratory. No request, for any of the above, will be entertained after the due date.

Reference

- i) Rosai and Ackerman's Surgical Pathology.
- ii) Modern Surgical Pathology.

Gulshan Yadav, MD
Consultant Pathologist