

<b>Patient Name</b>	Ms. MEERA	<b>Client Name</b>	Civil Hospital Sec-10	<b>Specimen Received</b>	16-10-19
<b>Age/Sex</b>	40 YRS/F			<b>Specimen Type</b>	Tissue
<b>Patient ID</b>	011910160254			<b>Collection Date</b>	16-10-19
<b>Specimen ID</b>	MOLQ/B-1970/19			<b>Report Date</b>	19-10-2019

## SURGICAL PATHOLOGY REPORT

Uterus with Cervix

### DIAGNOSIS

**Leiomyoma**

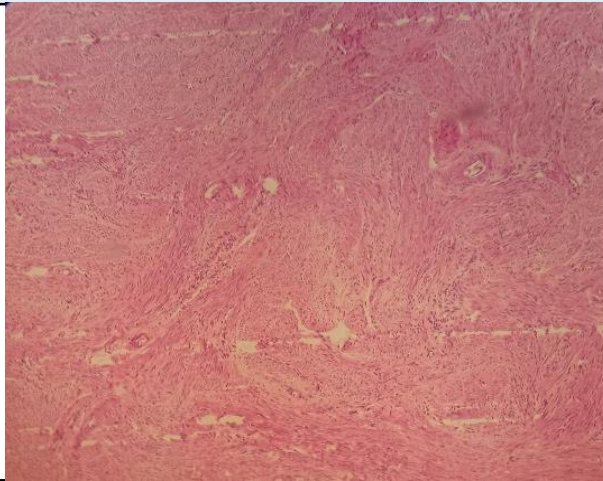

#### SPECIMEN

Uterus with Cervix

#### GROSS

Received 13x11cm uterus with cervix cut section shows 7.2x6.9 cm fibroid and obliterating endometrial cavity .

#### Microscopy

Section examined shows

- (1) Cervix with mononuclear inflammatory cells seen.
- (2) Fibroid with interlacing muscle bundles..

**Note :** All biopsy specimen will be stored for 15 (fifteen)days, block and slides for 5(five) years only from the time of receipt at the laboratory. No request ,for any of the above ,will be entertained after the due date.

#### Reference

- i) Rosai and Ackerman's Surgical Pathology.
- ii) Modern Surgical Pathology.

**Gulshan Yadav, MD**  
Consultant Pathologist